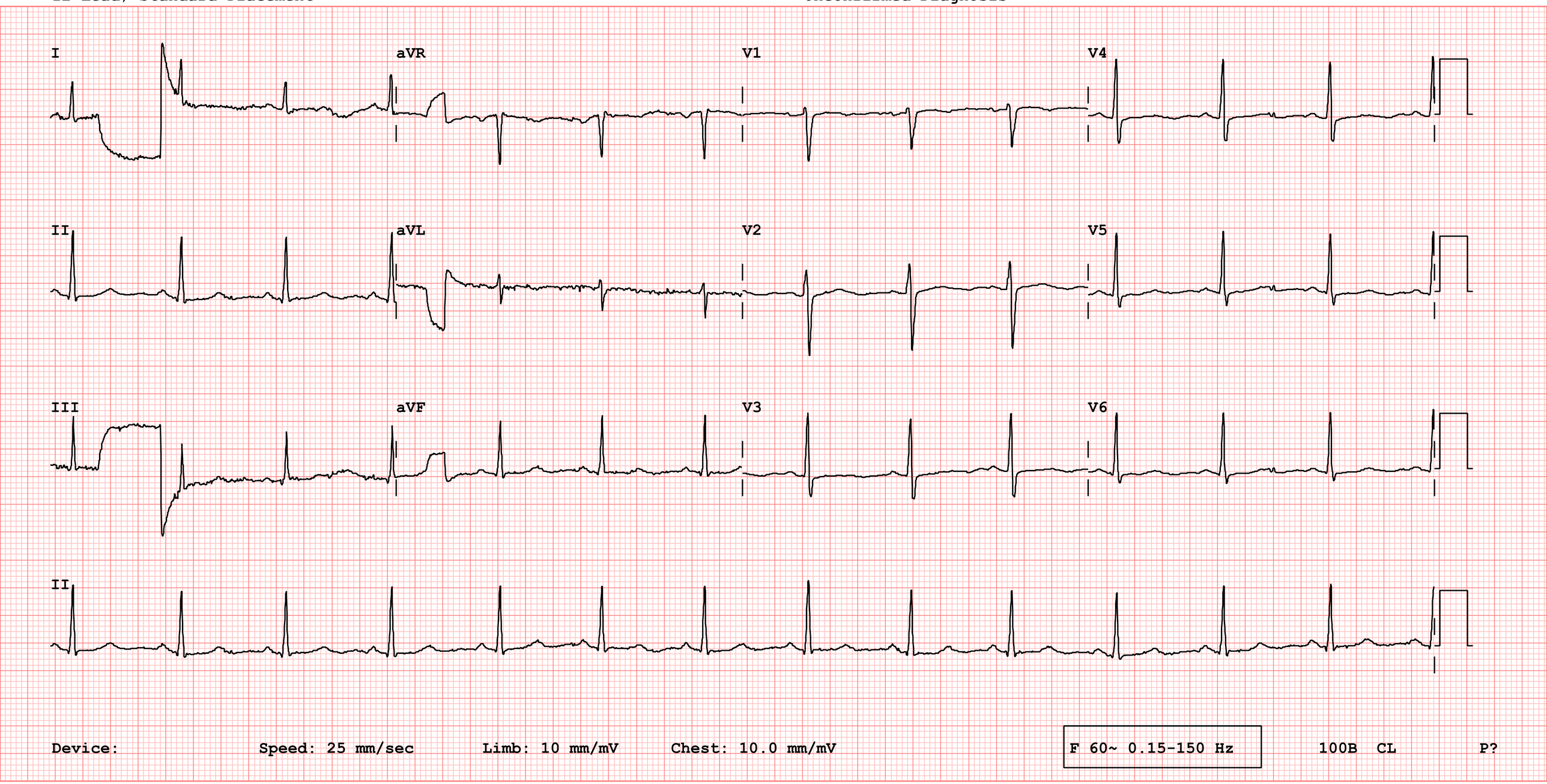
RAVI LAXMIKUMARI 15/11/2021 15:38:02

59 Years Female SRINIVASA HEART CENTRE,HNK,WGL.

Rate	80	. SINUS RHYTHM	normal P axis, V-rate 50- 99
RR	750	. BORDERLINE T WAVE ABNORMALITIES	T/QRS ratio < 1/20 or flat T
PR	134	. PROLONGED QT INTERVAL	QTc >510mS
QRSD	91		
QT	448		
QTcB	517		
QTcF	493		
--AXIS--			
P	46		
QRS	56		
T	59		

- ABNORMAL ECG -

12 Lead; Standard Placement Unconfirmed Diagnosis



Device: Speed: 25 mm/sec Limb: 10 mm/mV Chest: 10.0 mm/mV F 60~ 0.15-150 Hz 100B CL P?